

# EARLY DECREASE OF TYPE 1 CANNABINOID RECEPTOR BINDING AND PHOSPHODIESTERASE 10A ACTIVITY IN VIVO IN R6/2 HUNTINGTON MICE

Maarten Ooms<sup>1,2</sup>, Roma Rietjens<sup>2,3</sup>, Janaki Raman Rangarajan<sup>4</sup>, Kathleen Vunckx<sup>3</sup>, Sara Valdeolivas<sup>5</sup>, Frederik Maes<sup>4</sup>, Uwe Himmelreich<sup>2,6</sup>, Javier Fernandez-Ruiz<sup>5</sup>, Guy Bormans<sup>1,2</sup>, Koen van Laere<sup>2,3</sup>, Cindy Casteels<sup>2,3</sup>

<sup>1</sup>KU Leuven Laboratory of Radiopharmacy, Herestraat 49, 3000 Leuven, Belgium

<sup>2</sup>KU Leuven Molecular Small Animal Imaging Centre (MoSAIC), Herestraat 49, 3000 Leuven, Belgium

<sup>3</sup>KU Leuven and University Hospital Leuven Division of Nuclear Medicine and Molecular Imaging, Herestraat 49 bus 505, 3000 Leuven, Belgium

<sup>4</sup>KU Leuven Medical Image Computing (ESAT/PSI) Department of Electrical Engineering & Medical Imaging Research Center, Herestraat 49, 3000 Leuven, Belgium

<sup>5</sup>Universidad Complutense de Madrid Departamento de Bioquímica y Biología Molecular, Facultad de Medicina, Madrid, Spain

<sup>6</sup>KU Leuven Biomedical NMR Unit, Herestraat 49, 3000 Leuven, Belgium

## Introduction

Several lines of evidence imply early alterations in endocannabinoid and phosphodiesterase 10A (PDE10A) signaling in Huntington's disease (HD). Using [<sup>18</sup>F]MK-9470 and [<sup>18</sup>F]JNJ42259152 small-animal PET, we investigated for the first time cerebral changes in type 1 cannabinoid (CB1) receptor binding and PDE10A levels in vivo in pre-, early- and late symptomatic HD (R6/2) mice, in relation to brain morphology (MRI) and motor function.

## Methods

Ten R6/2 and 16 wild-type (WT) mice were investigated at 3 different time points between the age of 4 and 13 weeks. Parametric CB1 receptor and PDE10A images were anatomically standardized to Paxinos space and analyzed voxel-wise. Volumetric microMRI imaging was performed to assess HD pathology.

## Results

In R6/2 mice, CB1 receptor binding was decreased in comparison to WT in the bilateral caudateputamen, globus pallidus and thalamic nucleus at week 5 (-8.1%,  $p_{\text{height}} = 1.7 \cdot 10^{-5}$ ). Longitudinal follow-up showed further progressive decline compared to controls in a cluster comprising the bilateral hippocampus, caudate-putamen, globus pallidus, superior colliculus, thalamic nucleus and cerebellum (late vs. presymptomatic age:  $-13.7 \pm 3.1\%$  for R6/2 and  $+1.5 \pm 4.0\%$  for WT;  $p_{\text{height}} = 1.9 \cdot 10^{-5}$ ; Fig. 1). In R6/2 mice, PDE10A binding potential also decreased over time, to reach significance at early and late symptomatic HD (late vs. presymptomatic age:  $-79.1 \pm 1.9\%$  for R6/2 and  $+2.1 \pm 2.7\%$  for WT;  $p_{\text{height}} = 1.5 \cdot 10^{-4}$ ; Fig. 2). The observed changes in CB1 receptor and PDE10A binding were correlated to anomalies exhibited by R6/2 animals in motor function, while no correlation was found with MRI-based striatal volume.

## Conclusions

Our findings point to early regional dysfunctions in endocannabinoid and PDE10A signaling, involving the caudate-putamen and lateral globus pallidus, that may play a detrimental role in the progression of the disease in R6/2 animals. PET quantification of in vivo CB1 and/or PDE10A binding may thus be useful early biomarkers for HD. Our results also provide evidence of subtle motor deficits at earlier stages than previously described.

## Acknowledgement / References

Financial support of the Fund for Scientific Research, Flanders, Belgium (FWO/G.0972.13), and the KU Leuven In Vivo Molecular Imaging (IMIR) Consortium (KUL PF/10/017). Cindy Casteels is supported by a post-doctoral mandate of the Research Foundation Flanders.



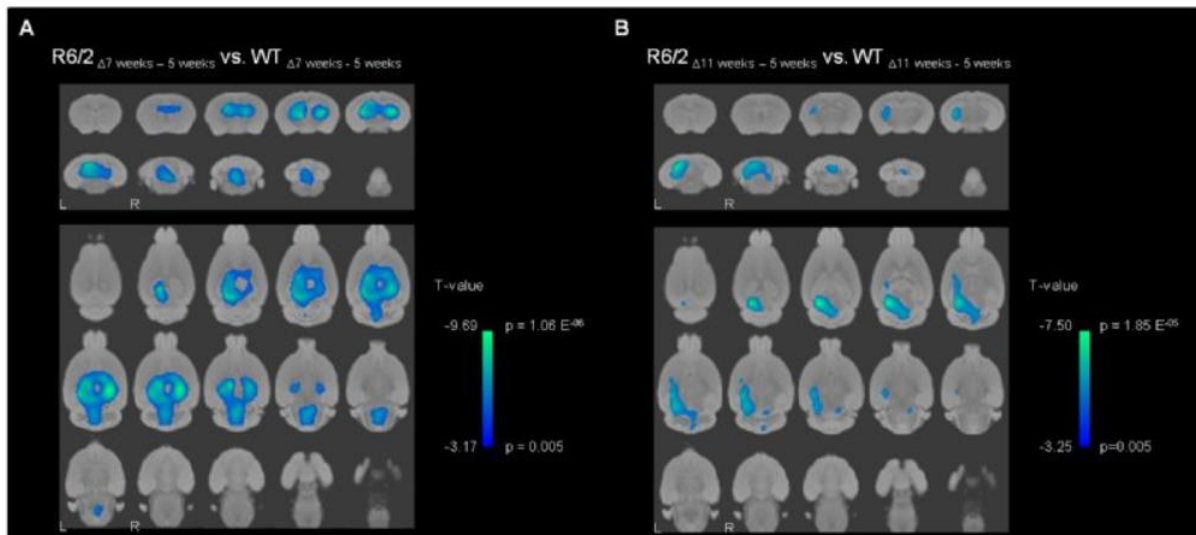

**Fig1:CB1 Receptor in R6/2: (A-B) Coronal and axial brain sections showing decreased [18F]MK-9470 binding in R6/2 mice over time, as compared to WT littermates. Significance is shown with a T statistic color scale. Images are in neurological convention.**

Image 1 of 2 supported by a post-doctoral mandate of the Research Foundation Flanders.



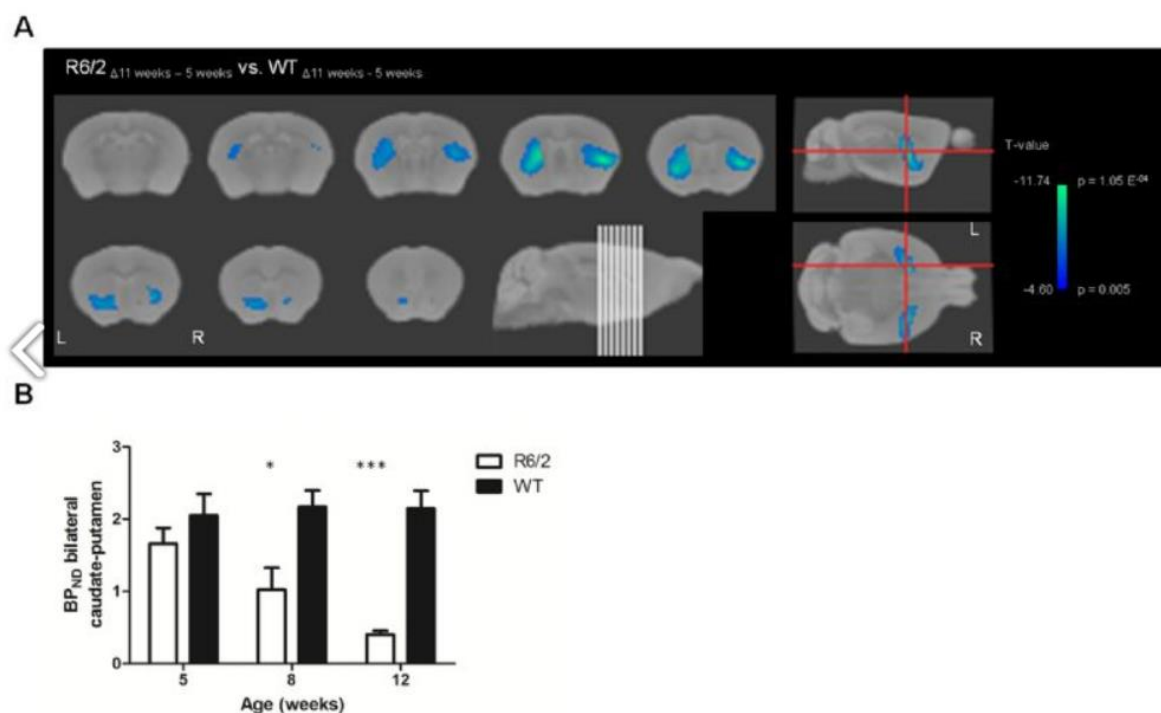

**Fig2: PDE10A in R6/2: (A) Coronal brain sections showing decreased PDE10A binding potential in R6/2 mice over time, as compared to WT littermates. Significance is shown with a T statistic color scale. (B) Histograms of BP values of the bilateral caudate-putamen in R6/2 and WT animals over time. 2-way ANOVA; \* $p < 0.05$ ; \*\*\* $p < 0.001$**

Image 2 of 2